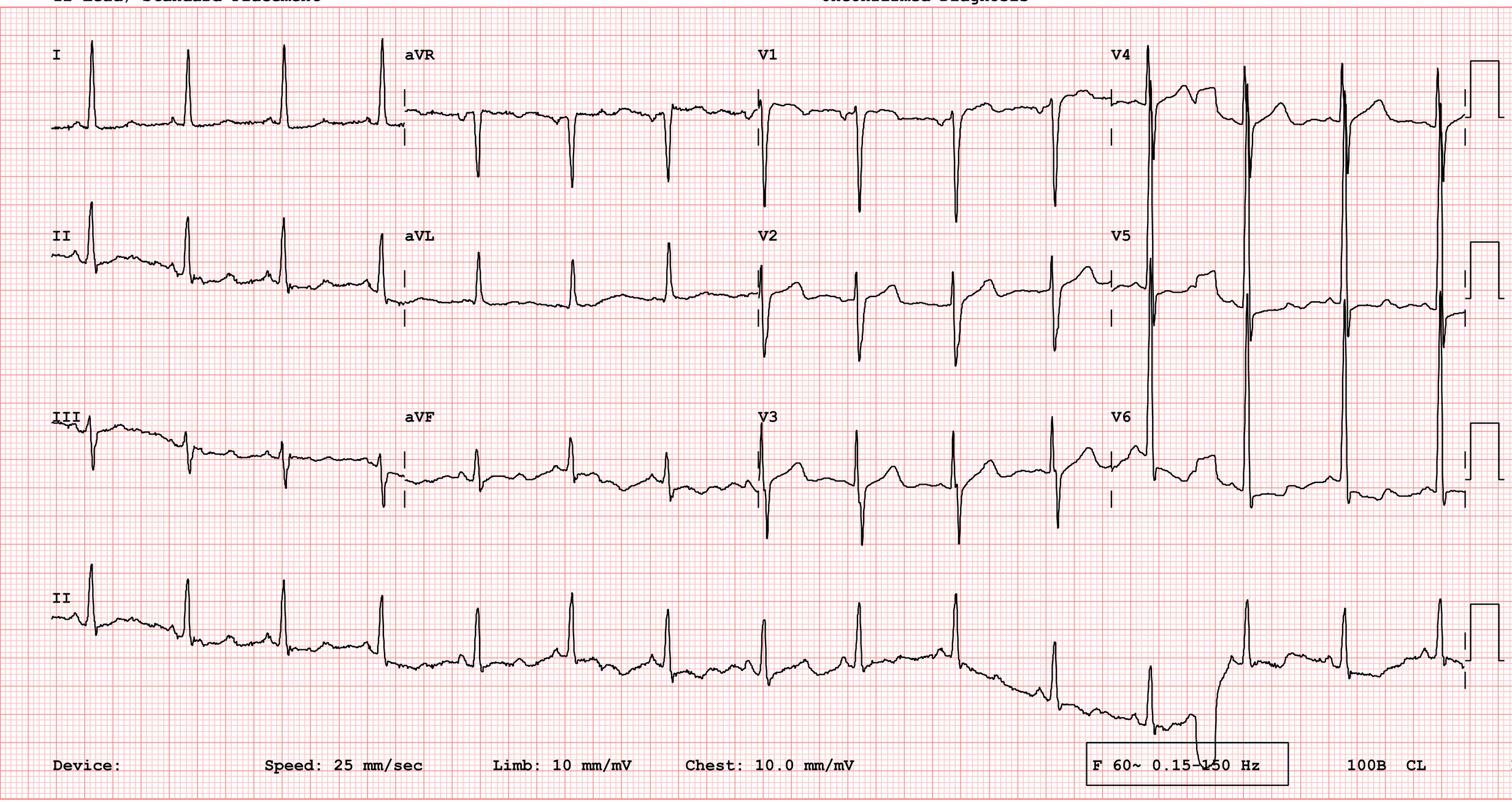
SHABDASATRULA VENKATAMMA 24/11/2022 12:39:40

87 Years Female SRINIVASA HEART CENTRE,HNK,WGL.

Rate	88	. SINUS RHYTHM	.....normal P axis, V-rate 50- 99
RR	682	. BORDERLINE SHORT PR INTERVAL	.....PR int <120mS
PR	113	. PROBABLE LEFT ATRIAL ENLARGEMENT	.....P >50mS, <-0.10mV V1
QRSD	92	. LEFT VENTRICULAR HYPERTROPHY	.....multiple voltage criteria
QT	360	. BORDERLINE T ABNORMALITIES, INFERIOR LEADS	.....T flat/neg, II III aVF
QTcB	436	. BASELINE WANDER IN LEAD(S) II,III,aVR,aVL,aVF	
QTcF	409		
--AXIS--			
P	59		
QRS	15		
T	20		

- ABNORMAL ECG -

12 Lead; Standard Placement Unconfirmed Diagnosis



Device: Speed: 25 mm/sec Limb: 10 mm/mV Chest: 10.0 mm/mV F 60~ 0.15-150 Hz 100B CL P?